



DOI: https://doi.org/10.53555/nnmhs.v8i1.1178

Publication URL: https://nnpub.org/index.php/MHS/article/view/1178

DERMOSCOPIC DISCOVERIES IN PSORIASIS AND SEBORRHEIC DERMATITIS ON THE SCALP AND RELATIONSHIP WITH MALADY SERIOUSNESS: THE SYSTEMATIC REVIEW AND METAANALYSIS

*1Yeyen Jani Sari Dabukke

Faculty of Medicine, University of Methodist, Indonesia*
*Email: dabukkeyeyen23@yahoo.com

*Corresponding Author: - dabukkeyeyen23@yahoo.com

Abstract: -

Dermoscopy has regularly been utilized for hair and scalp clutters. Dermoscopic examinations of psoriasis and seborrheic dermatitis injuries yielded diverse morphologies. This ponder pointed to examine the value of dermoscopy within the clinical separation of psoriasis and seborrheic dermatitis on the scalp and furthermore to assess its capacity in deciding illness seriousness. Method: This study using systematic review that search using keyword Psoriasis, Seborrheic Dermatitis and Dermoscopic Findings. Result: After final screening the author analysize 5 articles. As in methods, the author summarize 2 articles. Conclussion: dermoscopy could be a important and easy-to-use device for separating psoriasis and seborrheic dermatitis on the scalp indeed on the off chance that it doesn't have sufficient strength to determine malady seriousness. In expansion, there's a few differences and uncertainty concerning phrasing, which can be settled with future thinks about and the foundation of conventional terms.

Keywords: - Psoriasis; Seborrheic Dermatitis; Malady Seriousness; Dermoscopic



1. INTRODUCTION

Dermoscopy utilize in common dermatology is significantly expanding, because it is a noninvasive, down to earth device. This approach makes a difference to illustrate the pathogenesis of infection by empowering perception of morphological structures that cannot be seen by the exposed eye; subsequently, it improves demonstrative capability. It can be accommodating in examining inflammatory, irresistible and tumoral skin illnesses other than pigmented injuries [1-3]. In expansion, scalp and hair maladies can be analyzed by dermoscopy. The term "trichoscopy" is additionally utilized to portray this strategy [4-8]. Zalaudek et al.

[9] indeed portrayed dermoscopy as "the dermatologist's stethoscope" since of its increasing significance and day by day utilize.

Dermoscopy has regularly been utilized for hair and scalp clutters. Dermoscopic examinations of psoriasis and seborrheic dermatitis injuries yielded diverse morphologies. This ponder pointed to examine the value of dermoscopy within the clinical separation of psoriasis and seborrheic dermatitis and furthermore to assess its capacity in deciding seriousness.

Psoriasis and seborrheic dermatitis are both fiery skin illnesses showing with erythematous squamous injuries. Differential determination between psoriasis and seborrheic dermatitis can be greatly troublesome in a few cases, particularly when the injuries are restricted to the scalp. Biopsy may be required; indeed so, there are times when histopathological examination can be lacking for conclusion. Dermoscopic examinations of psoriasis and seborrheic dermatitis injuries yielded distinctive morphologies particularly in the microvascular structures so it can be valuable in separating these infections [10-19]. In this think about we examined the convenience of dermoscopy within the clinical separation of psoriasis and seborrheic dermatitis on the scalp and as unmistakable from past studies, the author too assessed relationship of dermoscopic discoveries with infection seriousness.

2. Methods

This study using systematic review that search using keyword Psoriasis, Seborrheic Dermatitis and Dermoscopic Findings. in Google Scholar, PubMed, and CrossRef. After final screening the author analysize 2 articles. As in methods, the author summarize 2 articles that mention in table 1.

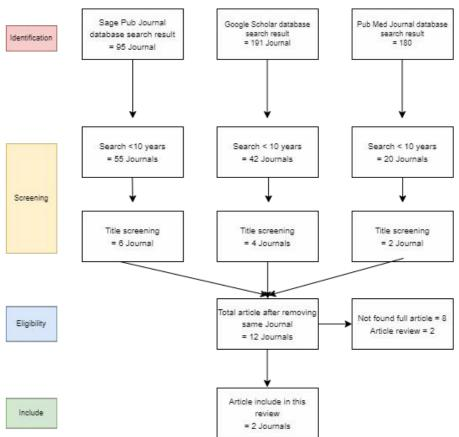

Diagram 1. Screening Flow Chart for Systematic Review

3. Discussion

Dermoscopic assessments of psoriasis injuries on the trunk or extremities spoken to a homogenous vascular design of ruddy dots/globules[10-14].

Videodermoscopic perceptions of psoriasis lesions on the scalp frequently uncover interfollicular turned circles, which are seen as ruddy dots/globules at lower amplifications and as polymorphous beaded circles at higher amplifications when the test is situated vertically on the scalp [15]. These vascular structures compare to stretched, widened capillaries within the dermal papilla and appear to relate with malady movement [15- 17]. Kim et al. [18] utilized the term



"glomerular vessels" for these expanded capillaries. In expansion, Kibar et al. [19] called a modern term "signet ring vessels"; be that as it may, we taken after the same phrasing as in Ross et al.'s [15] report, calling the same structures "polymorphous beaded circles." Ross et al. [15] too expressed that interfollicular basic loops correspond to typical capillaries within the papillary dermis, and they can be seen on ordinary sound scalp and all scalp dermatoses except discoid lupus erythematosus, as this includes decay.

The videodermoscopic examinations of seborrheic dermatitis showed that arborizing vessels and interfollicular straightforward circles were conspicuous designs which bent circles, ruddy dots/globules, and glomerular vessels were missing. In seborrheic dermatitis, epidermal hyperplasia isn't conspicuous, and evenly proliferating vessels along the subpapillary plexus are seen as arborizing vessels [4,15,18].

In our think about discoveries, which were congruous with the writing, the frequencies of interfollicular turned circles, ruddy dots/ globules, polymorphous beaded lines/circles, and glomerular vessels in psoriasis were altogether higher than those in seborrheic dermatitis. As unmistakable from past reports, we too compared the frequencies of diverse combinations of these designs between

Table 1. Summerize Dermoscopic Discoveries in Psoriasis and Seborrheic Dermatitis

Author	Origin	Method	Period	Result	Outcome
Ross EK, Vincenzi C, Tosti A	Dermatology and Laser Center Northwest, Bellingham, Italy.	Pictures (x20-70 amplification) gotten with videodermoscopy from 220 patients with different scalp and hair disarranges and 15 unaffected control subjects were looked into for recognizing highlig hts.	2006	Conditions assessed included psoriasis (23), seborrheic dermatitis (26), alopecia areata (58), androgenetic alopecia (64), unremitting telogen effluvium (7), trichotillomania (12), and essential cicatricial alopecia (30). Clinical highlights apparent to the bare eye were seen in extraordinary detail when videodermoscopy was utilized. Novel highlights (eg, yellow specks in alopecia areata) were moreover distinguished.	Utilize of videodermoscopy within the clinical assessment of scalp and hair disarranges moves forward ymptomatic capability pas t basic clinical assessment and uncovers novel highlights of infection, which may amplify clinical and pathogenetic understanding.
Miteva M, Tosti A.	Department of Dermatology and Cutaneous Surgery, University of Miami Miller School of Medicine, Miami, Florida	Literature Review	2012	Dermatoscopy may be a noninvasive symptomatic device that permits the acknowledgment of morphologic structures not unmistakable by the bare eye. Trichoscopy (scalp dermatoscopy and videodermatoscopy) is valuable for the conclusion and follow-up of hair and scalp disorders. However, it isn't broadly utilized within the administration of hair disarranges. This audit provides updated data from the writing and our involvement on the dermoscopic highlights of the foremost common hair and scalp clutters.	This will empower dermatologists to create quick analyze of tinea capitis and alopecia areata, recognize early androgenetic alopecia from telogen effluvium, and separate scarring from nonscarring alopecia.

bunches and we found that the frequencies of all combinations were altogether higher in psoriasis. Hence, when we identify one or more of the vascular structures specified over, it unequivocally recommends psoriasis,

In spite of the fact that we assessed them independently, we think that ruddy dots/ globules, glomerular vessels, polymorphous beaded lines/ circles, and interfollicular bent circles all speak to widened and elongated capillaries within the dermal papilla in psoriasis, which the assortment of names comes about from phrased inclinations. We observed that polymorphous beaded lines/ circles, which were identified when the dermoscope was set oppositely, begun to be seen as turned circles when the dermoscope was set extraneously, as Ross et al. [15] famous.

As a result, we think that dermoscopy can be useful in separating psoriasis and seborrheic dermatitis, because it permits us to secure morphological structures that are something else imperceptible to the bare eye. There's a few differing qualities and equivocalness concerning phrasing, which can be settled with future ponders and the foundation of customary terms. These microvascular designs are as a rule identified through videodermoscopy, but the plausibility of appearing them with handheld dermoscopes joined to advanced cameras, which are less demanding to utilize, increments the viability and convenience of this approach. In expansion, when such a strategy is utilized, the require for biopsy will decrease, and it'll be conceivable to get objective data amid treatment.



Conclusion

Dermoscopy could be a important and easy- to-use instrument for separating psoriasis and seborrheic dermatitis on the scalp indeed if it doesn't have sufficient strength to decide illness seriousness. In expansion, there's a few differences and equivocalness concerning phrasing, which can be settled with future ponders and the foundation of customary terms.

Conflicts of Interest: -

The author declares no conflict of interest. The funding sponsors had no role in the writing of the manuscript and in the decision to publish it.

References

- [1] Errichetti E, Stinco G. Dermoscopy in general dermatology: A Practical Overview. Dermatol Ther (Heidelb). 2016;6(4):471-507.
- [2] Lacarrubba F, Verzì AE, Dinotta F, Scavo S, Micali G. Dermatoscopy in inflammatory and infectious skin disorders. G Ital Dermatol Venereol. 2015;150(5):521-31.
- [3] Zalaudek I, Argenziano G, Di Stefani A, Ferrara G, Marghoob AA, Hofmann- Wellenhof R, Soyer HP, Braun R, Kerl H. Dermoscopy in general dermatology. Dermatology. 2006;212(1):7-18.
- [4] Miteva M, Tosti A. Hair and scalp dermatoscopy. J Am Acad Dermatol. 2012;67(5):1040-8.
- [5] Alkurt Kayıkçı M, Arıcan Ö. Dermoscopic findings of patients with alopecia areata. Turkiye Klinikleri J Med Sci. 2012;32(4):1064-71.
- [6] Rudnicka L, Olszewska M, Rakowska A, Slowinska M. Trichoscopy update 2011. J Dermatol Case Rep. 2011;5(4):82-8.
- [7] Rudnicka L, Rakowska A, Olszewska M. Trichoscopy: how it may help the clinician. Dermatol Clin. 2013;31(1):29-41.
- [8] Olszewska M, Rudnicka L, Rakowska A, Kowalska-Oledzka E, Slowinska M. Trichoscopy. Arch Dermatol. 2008;144(8):1007.
- [9] Zalaudek I, Lallas A, Moscarella E, Longo C, Soyer HP, Argenziano G. The dermatologist's stethoscope-traditional and new applications of dermoscopy. Dermatol Pract Concept. 2013;3(2):67-71.
- [10] Lallas A, Kyrgidis A, Tzellos TG, Apalla Z, Karakyriou E, Karatolias A, Lefaki I, Sotiriou E, Ioannides D, Argenziano G, Zalaudek I. Accuracy of dermoscopic criteria for the diagnosis of psoriasis, dermatitis, lichen planus and pityriasis rosea. Br J Dermatol. 2012;166(6):1198-205.
- [11] Pan Y, Chamberlain AJ, Bailey M, Chong AH, Haskett M, Kelly JW. Dermatoscopy aids in the diagnosis of the solitary red scaly patch or plaquefeatures distinguishing superficial basal cell carcinoma, intraepidermal carcinoma, and psoriasis. J Am Acad Dermatol. 2008;59(2):268-74.
- [12] Zalaudek I, Argenziano G. Dermoscopy subpatterns of inflammatory skin disorders. Arch Dermatol. 2006;142(6):808.
- [13] Vázquez-López F, Manjón-Haces JA, Maldonado-Seral C, Raya-Aquado C, Perez- Oliva N, Marghoob AA. Dermoscopic features of plaque psoriasis and lichen planus: new observations. Dermatology. 2003;207(2):151-6.
- [14] De Angelis R, Bugatti L, Del Medico P, Nicolini M, Filosa G. Videocapillaroscopic findings in the microcirculation of the psoriatic plaque. Dermatology. 2002;204(3):236-9. Ross EK, Vincenzi C, Tosti A. Videodermoscopy in the evaluation of hair and scalp disorders. J Am Acad Dermatol. 2006;55(5):799-806.
- [15] Rosina P, Zamperetti MR, Giovannini A, Girolomoni G. Videocapillaroscopy in the differential diagnosis between psoriasis and seborrheic dermatitis of the scalp. Dermatology. 2007;214(1):21-4.
- [16] Tosti A, Torres F. Dermoscopy in the diagnosis of hair and scalp disorders. Actas Dermosifiliogr. 2009;100:114-9.
- [17] Kim GW, Jung HJ, Ko HC, Kim MB, Lee SJ, Kim DW, Kim BS. Dermoscopy can be useful in differentiating scalp psoriasis from seborrhoeic dermatitis. Br J Dermatol. 2011;164(3):652-6.
- [18] Kibar M, Aktan Ş, Bilgin M. Dermoscopic findings in scalp psoriasis and seborrheic dermatitis; two new signs; signet ring vessel and hidden hair. Indian J Dermatol. 2015;60(1):41-5