DOI: https://doi.org/10.61841/gn2zc152

Publication URL: https://nnpub.org/index.php/MHS/article/view/2048

THE SYSTEMATIC REVIEW OF THE COMPLICATIONS AND OUTCOMES OF POST PEDIATRIC CRANIOPLASTY

^{1*}Steven, ²Jessica Oktavia, ³Irene, ⁴Irawan Wahyudi

^{1*}General Practitioner, Setio Husodo General Hospital, Indonesia
²General Practitioner, PIK Pain Rehab Clinic, Indonesia
³General Practitioner, Lumina Aesthetic Clinic, Indonesia
⁴Plastic Surgeon, Murni Teguh Sudirman Jakarta Hospital, Indonesia

Correspondence Author: drstevenbiomed@gmail.com

ABSTRACT

Background: Difficulties from cranioplasty are normal in pediatric patients. Be that as it may, insights on cranioplasty procedures, intricacies, and long haul impacts are not surely known. This study does an extensive writing survey to give an outline of current cranioplasty rehearses in youngsters.

Methods: By comparing itself to the standards set by the Preferred Reporting Items for Systematic Review and Meta-Analysis (PRISMA) 2020, this study was able to show that it met all of the requirements. So, the experts were able to make sure that the study was as up-to-date as it was possible to be. For this search approach, publications that came out between 2014 and 2024 were taken into account. Several different online reference sources, like Pubmed and SCIENCE DIRECT, were used to do this. It was decided not to take into account review pieces, works that had already been published, or works that were only half done.

Result: In the PubMed database, the results of our search brought up 100 articles, whereas the results of our search on SCIENCE DIRECT brought up 417 articles. The results of the search conducted for the last year of 2014 yielded a total 17 articles for PubMed and 7 articles for SCIENCE DIRECT. In the end, we compiled a total of 5 papers, 3 of which came from PubMed and 2 of which came from SCIENCE DIRECT. We included five research that met the criteria.

Conclusion: In summary, the complications for carnioplasty are quite common. Furthermore, the present research lacks well-documented and comparable outcome factors, implying that prospective, long-term multicenter cohort studies are required to optimize cranioplasty procedures in children who will undergo cranioplasty following craniectomy.

Keyword: Pediatric cranioplasty, outcome, complicatio

NPublication

INTRODUCTION

Cranioplasty is a significant piece of a medical procedure for cranial vault growths, contaminations, wounds, and inborn irregularities. The honesty of the calvarium is reestablished, which safeguards the fundamental mind, upgrades cosmesis, and, in particular, assists with establishing a homeostatic climate for the autoregulation of cerebral blood stream. Pediatric elements vary from those of grown-ups because of changes in life systems and the outcomes of cranial turn of events.¹

Ordinary skull development and improvement are firmly directed processes that happen at the osteogenic points of interaction of the cranial stitches. The calvarial bone boundaries and encompassing tissues above and beneath join to create a complex. The cranial stitches stay in one piece from earliest stages to early adulthood because of facilitated bone testimony and resorption as the skull extends to address the issues of the creating cerebrum. Notwithstanding, when this sensitive balance is broken, various pathologic ailments arise, which, whenever left untreated, may bring about visual and mental lacks.²

In the pediatric populace, an ideal cranioplasty material ought to coordinate with the adjoining bone and 'develop' with the kid's calvarial development. Other significant properties are accessibility, cost viability, low weight, nonmagnetic, radiolucent, sterile, and basic association with the calvarium. The goal is to pick the most secure material with the least impacts, which will bring about lower bleakness and a higher achievement rate while being savvy. Materials for cranioplasty are arranged into three sorts: natural, manufactured natural, and inorganic. Natural cranioplasty materials comprise of autograft (gathered from a similar individual), allograft (bone unite from someone else), and xenograft (got from another species).³

Engineered natural materials ("biomaterials") are made out of normal bone minerals or proteins present in the human body. Models incorporate bone morphogenetic protein and hydroxyapatite. The two grown-ups and youngsters generally depend on autologous bone and biomaterials for cranial fix. Inorganic substances need natural movement. These incorporate methyl methacrylate, silicone, permeable polyethylene, titanium network, and bioactive glass.¹

While different examinations have upheld the utilization of biomaterials in grown-up cranioplasty, the proof in pediatrics is fairly restricted. The utilization of biomaterials as a substrate for cranioplasty as opposed to autologous bone is disputable in pediatrics as a result of the potential destructive impacts brought about by a non-adaptable, unfamiliar material on typical cranial development, intracranial movement of the biomaterial, expanded occurrence of disease, fiery tissue response, and material breaking down or crack.⁴

Because of a lack of information and going against data, there is no undeniable proof to propose an ideal material for pediatric cranioplasty as of now. A superior information on the best material to use in the pediatric populace is basic since kids are in danger of having numerous tasks for cranial remaking, encountering deferred neurological recuperation, or experiencing depressed fold disorder.

METHODS

Protocol

By following the rules provided by Preferred Reporting Items for Systematic Review and Meta-Analysis (PRISMA) 2020, the author of this study made certain that it was up to par with the requirements. This is done to ensure that the conclusions drawn from the inquiry are accurate.

Criteria for Eligibility

For the purpose of this literature review, we review published literature contains the complications and outcomes of pediatric cranioplasty. This is done to provide an explanation and improve the handling of treatment at the patient. As the main purpose of this paper, to show the relevance of the difficulties that have been identified as a whole.

In order for researchers to take part in the study, it was necessary for them to fulfil the following requirements: 1) The paper needs to be written in English. In order for the manuscript to be considered for publication, it needs to meet both of these requirements. 2) The studied papers include several that were published after 2013, but before the time period that this systematic review deems to be relevant. Examples of studies that are not permitted include editorials, submissions that do not have a DOI, review articles that have already been published, and entries that are essentially identical to journal papers that have already been published.

Search Strategy

We used "pediatric cranioplasty", "complications" and "outcomes" as keywords. The search for studies to be included in the systematic review was carried out using the PubMed and SCIENCE DIRECT databases by inputting the words: (("outcome"[All Fields] OR "outcomes"[All Fields]) AND ("complicances"[All Fields] OR "complicate"[All Fields] OR "complicates"[All Fields] OR "complicates" [All Fields] OR "complication" [All Fields] OR "complication" [All Fields] OR "complications" [All Fields] OR "complications"

NNPublication

(("paediatrics"[All Fields] OR "pediatrics"[MeSH Terms] OR "pediatrics"[All Fields] OR "paediatric"[All Fields] OR "pediatric"[All Fields]) AND ("cranioplasties"[All Fields] OR "cranioplasty"[All Fields]))) AND ((ffrft[Filter]) AND (2014:2024[pdat])) used in searching the literature.

Data retrieval

After reading the abstract and the title of each study, the writers performed an examination to determine whether or not the study satisfied the inclusion criteria. The writers then decided which previous research they wanted to utilise as sources for their article and selected those studies. After looking at a number of different research, which all seemed to point to the same trend, this conclusion was drawn. All submissions need to be written in English and can't have been seen anywhere else.

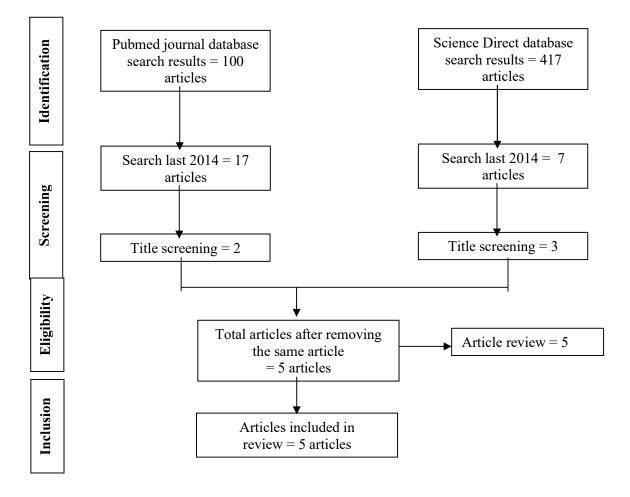

Figure 1. Article search flowchart

Only those papers that were able to satisfy all of the inclusion criteria were taken into consideration for the systematic review. This reduces the number of results to only those that are pertinent to the search. We do not take into consideration the conclusions of any study that does not satisfy our requirements. After this, the findings of the research will be analysed in great detail. The following pieces of information were uncovered as a result of the inquiry that was carried out for the purpose of this study: names, authors, publication dates, location, study activities, and parameters.

Quality Assessment and Data Synthesis

Each author did their own study on the research that was included in the publication's title and abstract before making a decision about which publications to explore further. The next step will be to evaluate all of the articles that are suitable for inclusion in the review because they match the criteria set forth for that purpose in the review. After that, we'll determine which articles to include in the review depending on the findings that we've uncovered. This criteria is utilised in the process of selecting papers for further assessment. in order to simplify the process as much as feasible when selecting papers to evaluate. Which earlier investigations were carried out, and what elements of those studies made it appropriate to include them in the review, are being discussed here.

RESULT

In the PubMed database, the results of our search brought up 100 articles, whereas the results of our search on SCIENCE DIRECT brought up 417 articles. The results of the search conducted for the last year of 2014 yielded a total 17 articles for PubMed and 7 articles for SCIENCE DIRECT. In the end, we compiled a total of 5 papers, 3 of which came from PubMed and 2 of which came from SCIENCE DIRECT. We included five research that met the criteria.

Yang, et al⁵ (2017) showed that spring development was most clear soon after spring implantation. By the principal day following a medical procedure, the speed of development had been decreased to a base. The clinical benefits of springhelped cranioplasty got from an expansion in bitemporal width, which concealed foremost bossing. Prevalent occipital volume extension brought about more noteworthy occipital unmistakable quality, permitting the occiput to redesign into a more round shape.

Nakajima, et al⁶ (2020) showed that notwithstanding insert type, none of the cases required reoperation. Moreover, none of the patients fostered a disease or were presented to a gadget. Be that as it may, deferred expanding was seen all through the subsequent period after plate resorption. Resorbable plates instigate subcutaneous edema, which generally settle all alone. Nguyen, et al⁷ (2018) showed that CAD-CAM alloplast reconstruction is a successful but pricey therapy for complex pediatric craniofacial deformities. Explantation is not always required when an implant becomes infected. The reconstruction algorithm is presented.

	Table 1. The litelature include in this study						
Author	Origin	Method	Sample	Result			
Yang et al, 2017 ⁵	Australia	Prospective non randomized observational study	16 patients	For scaphocephalic patients, the pre-and post-usable CIs were 0.70 and 0.74, separately ($p = 0.001$). Cranial widening toward standardizing values was seen ($p = 0.0005$). All through the treatment period, the distance between the spring foot plates expanded consistently. SAC affected the front facing and occipital points, in spite of clear clinical enhancements in front facing bossing and occipital unmistakable quality. CT examination uncovered a general reduction in foremost cerebral volume ($p = 0.01$) and an overall expansion in unrivaled occipital volume ($p =$ 0.03).			
Nakajima et al, 2020 ⁶	Japan	Prospevtive study	24 patients	24 patients matured a half year to 69.4 years (middle: 3.5 years) were observed for over 30 months. Notwithstanding insert type, none of the patients required a reoperation. Moreover, none of the patients fostered a disease or were presented to a gadget. Be that as it may, two youngsters matured 6 and 22 months who went through cranioplasty for craniosynostosis, as well as another patient matured 148 months who got cranioplasty for cranial deformation, showed plate-related swelling in the scalp over the span of resorption somewhere in the range of 7 and a year of follow- up. The lumps were portrayed			

Table 1. The litelature include in this study

				by expanding without
				uneasiness or redness and vanished unexpectedly in the span of year and a half of understand up, which was remembered to happen after the plate had been retained.
Nguyen et al, 2018 ⁷	USA	Retrospective study	136 patients	Somewhere in the range of 2003 and 2014, 136 patients (69 male; 67 female; mean age 11.5 years (3-22 years); mean subsequent 30 months) went through customized craniofacial recreation utilizing Look (n = 72), PMMA (n = 42), and titanium (n = 22) inserts (trim = 93; onlay = 43). Signs included inherent contortions (26.5%), decompressive craniectomies (25.0%), cancer surrenders (14.0%), and post-injury (6.6%). Embed costs for Look (\$7703 computer aided design) and PMMA (\$8328 computer aided design) (p < 0.0005). Six patients (4.4%) required a medical procedure for disease, which included water system and anti-toxin therapy, with three patients going through fruitful embed rescue. All diseases occurred in the Look bunch. Five patients (3.7%) had their inserts taken out due to contamination, late openness, or late breakage.
Burge et al, 2023 ⁸	USA	Retrospective study	51 patients	Generally speaking, there were no tremendous contrasts between the two gatherings as far as age, orientation, antagonistic setting type, cranial deformity etiology, or cranial imperfection side. The complexity rate between the two transfer bunches was 18%. In any case, there were no massive contrasts between the two gatherings as far as outcomes, which included disease, join disappointment or resorption, wound breakdown or corruption, resultant bone distortion, or hematoma. There was a significant variety in the etiology of issues across patients, with patients who required a cranioplasty after a

				past hemicraniectomy being roughly multiple times bound to have a difficulty ($P = 0.045$).
Dvoracek et al, 2020 ⁹	USA	Retrospective study	7 patients	Seven people (mean age: 4.2 years) were found, with a normal development of 4.0 years. Registered tomography was performed preceding demineralized bone network and resorbable lattice bilaminate cranioplasty, as well as no less than one year after the fact. Absconds were distinguished and the need for revision was assessed. All patients had craniectomy with hemidural scarring. Five patients had autologous bone fold cranioplasty with basically complete osteolysis, while two patients had their bone folds conceded before demineralized bone network and resorbable lattice bilaminate cranioplasty. Demineralized bone lattice and resorbable cross section bilaminate cranioplasty brought about conflicting and unfortunate solidification, with hard inclusion staying unaltered at postoperative development.

Burge, et al⁸ (2023) showed that there was no way to see a distinction in confusions among prosthetic and split-thickness autologous unions in pediatric patients in perilous conditions. Patients who have gone through an earlier hemicraniectomy will generally have a higher gamble of inconveniences after cranioplasty.

Dvoracek, et al⁹ (2020) showed that after 2.5 years, all patients required broad restorative cranioplasty. Six of the amendments were finished effectively utilizing permeable polyethylene, while the leftover patient had trade cranioplasty, with a normal subsequent season of 1.4 years. Despite the fact that demineralized bone lattice and resorbable cross section bilaminate are fitting for essential cranioplasty, they ought to be stayed away from in circumstances of harmed or tainted dura and supplanted with engineered materials or trade cranioplasty.

DISCUSSION

This systematic review involved a total of 234 data of the complications and outcomes of paediatric cranioplasty. After 2.5 years, all patients required significant remedial cranioplasty. Six of the modifications were effectively done utilizing permeable polyethylene, while the leftover patient had trade cranioplasty, with a normal development of 1.4 years. In spite of the fact that demineralized bone network and resorbable cross section bilaminate are reasonable for essential cranioplasty, they ought to be kept away from in instances of harmed or tainted dura and subbed with engineered materials or trade cranioplasty.

Autologous cranioplasty is viewed as the highest quality level for both adolescent and grown-up populaces. Subsequently, when available and appropriate, this technique is the most broadly utilized. The upsides of utilizing autologous bone incorporate a diminished gamble of disease and less dislodgement or deterioration due to speedier revascularization and combination with the encompassing bone. Autologous likewise intends that there is no host dismissal and that it coordinates well with the cranial cavity, bringing about a diminished gamble of break. Perhaps of the main drawback in the pediatric age range is the accessibility of autologous bone. Moreover, eliminating autologous bone requirements a delayed careful time, benefactor site distress and contamination, join resorption, and moves molding to the deformity.¹⁰

Cranial bone is a three-section structure comprised of a mouldable internal and external cortex isolated by a mediating diploic hole. The diploic hole incorporates delicate cancellous bone, permitting the skull to be broken into unmistakable

bone pieces with comparative size, shape, and form. These bone pieces increment the quantity of suitable autologous bone joins and can be used to reestablish the cranial vault. At the point when accessible, autologous split calvarial unite is the ideal material on the grounds that deep down's comparative beginning, huge measure of material available, single usable site, flexibility, and helpful adjusted shape. Sadly, there are not many contributor areas available for small kids.¹¹

Particulate bone unions are made out of little particles of autologous corticocancellous bone, hematopoietic, and mesenchymal marrow. Particulate calvarial bone unions can be produced using either the ectocortex or the endocortex of a full thickness bone piece of the calvarium. The particulate bone transfer is made by removing minute pieces of bone with a low-speed, hand-driven digit and support. As a result of its corticocancellous molecule engineering, the molecule relocate holds its osteogenic, osteoinductive, and osteoconductive potential, is promptly vascularized and changed to match the imperfection, and keeps up with more volume. Most prominently, molecule join gathering doesn't need a created diploic hole, making it the best material for infants and more youthful kids .¹²

Change of cranioplasty is a sort of autologous cranioplasty in which a full-thickness primary bone transfer is taken from a sensibly ordinary piece of the skull to address the bony deficiency. The contributor site is hence treated with particulate bone unite got from the endocortex of the primary join or the ectocortex of the flawless skull. Trade cranioplasty doesn't need an extra giver site and can be utilized to fix enormous cranial deformities that would be hard to treat with a split calvarial or rib unite. It works in all age gatherings, even exceptionally youthful children whose diploic space has not yet advanced.¹²

The utilization of biomaterials as opposed to autologous bone unions in pediatric cranioplasty is questioned. In spite of many years of procedure refinement, no single technique has demonstrated better or acquired far reaching acknowledgment. Inherent deformities, osteomyelitis, injury, growth extraction, decompressive treatments, and contaminated or resorbed bone folds subbed during standard neurosurgery are potential reasons for full thickness calvarial irregularities. Calvarial oddities put the cerebrum in danger and can cause critical restorative grimness, particularly assuming that the irregularity is huge. They can likewise adversely affect lively, school-matured young people. The most widely recognized benefactor locales for full thickness calvarial shortages are parted calvarial joins and split ribs.⁴

Indeed, even the alleged highest quality level, autologous cranioplasty, is helpless to resorption. The multifaceted design of the rising skull in the pediatric populace intensifies the issue. Autologous bone unions are as yet the favored choice for adolescent cranioplasty on the grounds that they limit the presentation of unfamiliar materials into the body and immediately coordinate into the skull.¹²

The skull is thin, particulate bone joins or trade cranioplasty have regularly been liked over parted calvarial unites for newborn children. Manufactured materials are suggested for youngsters younger than seven because of an expanded gamble of bone resorption. Tweaked bioceramic inserts developed of macroporous hydroxyapatite might be a practical choice for youths younger than seven.¹²

CONCLUSION

In summary, complexities and complications from carnioplasty are very common. Besides, the ongoing review needs legitimate and comparable result rules, accentuating that imminent, long haul multicenter associate examinations are expected to upgrade cranioplasty methods in youngsters who will have cranioplasty after craniectomy.

REFERENCE

- [1] Khader BA, Towler MR. Materials and techniques used in cranioplasty fixation: A review. Vol. 66, Materials Science and Engineering C. Elsevier Ltd; 2016. p. 315–22.
- [2] Beederman M, Farina EM, Reid RR. Molecular basis of cranial suture biology and disease: Osteoblastic and osteoclastic perspectives. Vol. 1, Genes and Diseases. Chongqing University; 2014. p. 120–5.
- [3] Park EK, Lim JY, Yun IS, Kim JS, Woo SH, Kim DS, et al. Custom-Made Three-Dimensional-Printed Titanium Implants for Skull Defects. J Craniofac Surg. 2016;27(4):943–9.
- [4] Williams L, Fan K, Bentley R. Titanium cranioplasty in children and adolescents. Journal of Cranio-Maxillofacial Surgery. 2016;789–94.
- [5] Yang OO, Marucci DD, Gates RJ, Rahman M, Hunt J, Gianoutsos MP, et al. Analysis of the cephalometric changes in the first 3 months after spring-assisted cranioplasty for scaphocephaly. Journal of Plastic, Reconstructive & Aesthetic Surgery. 2017;70(5):637–85.
- [6] Nakajima Y, Sakamoto Y, Miwa T, Yoshida K, Kishi K. Complications of craniofacial surgery using the ultrasonic-assisted pinned resorbable system: A prospective report with a minimum follow-up of 30 months. Journal of Plastic, Recronstuctive & Aesthetic Surgery. 2020;586–9.
- [7] Nguyen PD, Khechoyan DY, Phillips JH, Forrest CR. Custom CAD/CAM implants for complex craniofacial reconstruction in children: Our experience based on 136 cases. Journal of Plastic, Reconstructive & Aesthetic Surgery. 2018;71(11):1609–17.

NN Publication

- [8] Burge KG, Soto E, Derise N, Rocque BG, Grant 3rd JH, Myers RP. Pediatric Cranioplasty Patients With Hostile Reconstructive Environments: Split Calvarial Versus Prosthetic Implant. Ann Plast Surg . 2023;90:337–41.
- [9] Dvoracek LA, Lee JY, Ayyash A, Losee JE, Goldstein JA. Demineralized Bone Matrix and Resorbable Mesh Bilaminate Cranioplasty Is Ineffective for Secondary Reconstruction of Large Pediatric Cranial Defects. Plast Reconstr Surg. 2020;145(1):137–41.
- [10] Shah AM, Jung H, Skirboll S. Materials used in cranioplasty: a history and analysis. Neurosurg Focus. 2014;36:19.
- [11] Vercler CJ, Sugg KB, Buchman SR. Split cranial bone grafting in children younger than 3 years old: debunking a surgical myth. Plast Reconstr Surg. 2014;133:822–7.
- [12] Salam AA, Ibbett I, Thani N. Paediatric cranioplasty: A review. Interdiscip Neurosurg. 2018 Sep 1;13:59–65.